

PMC full text: [Int J Trichology. 2020 Mar-Apr; 12\(2\): 97-98.](#)

Published online 2020 May 5. doi: [10.4103/ijt.ijt.27.20](#)

▸ [Copyright/License](#) [Request permission to reuse](#)

<< Prev Figure 1 Ne

Figure 1



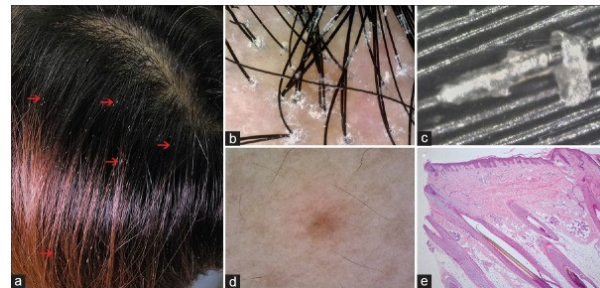

(a) Clinical image: Tons of dandruff-like hair casts over the head (red arrows). (b) Trichoscopy: Perifollicular erythema, fibrotic white dots, and silver-white peripilar keratin casts around the emerging hair shafts. (c) Trichoscopy: A firm, silver-white, 6-mm long hair cast along the scalp hair. (d) Dermoscopy: Perifollicular diffuse blue-gray peppering pattern and disappearance of follicular ostia in abdomen. (e) Histopathologic examination: Perifollicular mucinous fibrosis with lymphocytic infiltration of the upper portions of the hair follicles (H and E, ×40)

Follow us



News blog



Technical blog



Twitter



YouTube

About

[About Europe PMC](#)
[Funders](#)
[Joining Europe PMC](#)
[Governance](#)
[Roadmap](#)
[Outreach](#)

Tools

[Tools overview](#)
[ORCID article claiming](#)
[Journal list](#)
[Grant finder](#)
[External links service](#)
[RSS feeds](#)
[Annotations](#)
[Annotations submission service](#)

Developers

[Developer resources](#)
[Articles RESTful API](#)
[Grants RESTful API](#)
[API case studies](#)
[SOAP web service](#)
[Annotations API](#)
[OAI service](#)
[Bulk downloads](#)
[Developers Forum](#)

Help

[Help using Europe PMC](#)
[Search syntax reference](#)
[Contact us](#)

Contact us

[Helpdesk](#)
[Feedback](#)
[Twitter](#)
[Blog](#)
[Tech blog](#)
[Developer forum](#)

Let us know how we are doing.

[Give feedback](#)

Europe PMC is part of the ELIXIR infrastructure

Europe PMC is an ELIXIR Core Data Resource [Learn more >](#)

Europe PMC is a service of the Europe PMC Funders' Group, in partnership with the European Bioinformatics Institute; and in cooperation with the National Center for Biotechnology Information at the U.S. National Library of Medicine (NCBI/NLM). It includes content provided to the PMC International archive by participating publishers.

[Contact us](#) | [Privacy](#) | [Terms of use](#) | [Copyright](#) | [Accessibility](#)